OPEN

The European Society of Gynaecological Oncology (ESGO), the International Society for the Study of Vulvovaginal Disease (ISSVD), the European College for the Study of Vulval Disease (ECSVD), and the European Federation for Colposcopy (EFC) Consensus Statement on the Management of Vaginal Intraepithelial Neoplasia

Vesna Kesic, MD,¹ Xavier Carcopino, MD,² Mario Preti, MD,³ Pedro Vieira-Baptista, MD,^{4,5} Federica Bevilacqua, MD,³ Jacob Bornstein, MD,⁶ Cyrus Chargari, MD,⁷ Maggie Cruickshank, MD,⁸ Emre Erzeneoglu, MD,⁹ Niccolò Gallio, MD,³ Murat Gultekin, MD,¹⁰ Debra Heller, MD,¹¹ Elmar Joura, MD,¹² Maria Kyrgiou, MD,^{13,14} Tatjana Madić, MD,¹⁵ François Planchamp, MD,¹⁶ Sigrid Regauer, MD,¹⁷ Olaf Reich, MD,¹⁸ Bilal Esat Temiz, MD,¹⁹ Linn Woelber, MD,^{19,20} Jana Zodzika, MD,²¹ and Colleen Stockdale, MD²²

Abstract: The European Society of Gynaecological Oncology (ESGO), the International Society for the Study of Vulvovaginal Disease (ISSVD), the European College for the Study of Vulval Disease (ECSVD), and the European Federation for Colposcopy (EFC) developed consensus statements on pre-invasive vulvar lesions in order to improve the quality of care for patients with vaginal intraepithelial neoplasia (VaIN). The management of VaIN varies according to the grade of the lesion: VaIN 1 (low grade vaginal squamous intraepithelial lesions (SIL)) can be subjected to follow-up, while VaIN 2–3 (high-grade vaginal SIL) should be treated. Treatment needs individualization according to the patient's characteristics, disease extension and previous therapeutic procedures. Surgical excision is the mainstay of treatment and should be performed if invasion cannot be excluded. Total vaginectomy is used only in highly selected cases of ex-

tensive and persistent disease. Carbon dioxide (CO_2) laser may be used as both an ablation method and an excisional one. Reported cure rates after laser excision and laser ablation are similar. Topical agents are useful for persistent, multifocal lesions or for patients who cannot undergo surgical treatment. Imiquimod was associated with the lowest recurrence rate, highest human papillomavirus (HPV) clearance, and can be considered the best topical approach. Trichloroacetic acid and 5-fluorouracil are historical options and should be discouraged. For VaIN after hysterectomy for cervical intraepithelial neoplasia (CIN) 3, laser vaporization and topical agents are not the best options, since they cannot reach epithelium buried in the vaginal scar. In these cases surgical options are preferable. Brachytherapy has a high overall success rate but due to late side effects should be reserved for poor surgical candidates, having multifocal disease, and with failed prior treatments. VaIN tends to recur and ensuring patient adherence to close follow-up visits is of

¹Medical Faculty, University of Belgrade, Clinic of Obstetrics and Gynecology, University Clinical Center of Serbia, Belgrade, Serbia; ²Department of Obstetrics and Gynaecology, Hôpital Nord, APHM, Aix-Marseille University (AMU), Univ Avignon, CNRS, IRD, IMBE UMR 7263, 13397, Marseille, France; ³Department of Surgical Sciences, University of Torino, Torino, Italy; 4Lower Genital Tract Unit Centro Hospitalar de São João, Porto, Portugal; 5Hospital Lusiadas, Porto, Portugal; 6Galilee Medical Center and Azrieli Faculty of Medicine, Bar-Ilan, Israel; ⁷Department of Radiation Oncology, Gustave Roussy Cancer Campus, Villejuif, France; ⁸Aberdeen Centre for Women's Health Research, University of Aberdeen, Aberdeen, United Kingdom; 9Faculty of Medicine, Department of Obstetrics and Gynecology, Division of Gynaecological Oncology, Hacettepe University, Ankara, Turkey; ¹⁰Division of Gynaecological Oncology, Department of Obstetrics and Gynaecology, Hacettepe University Faculty of Medicine, Ankara, Turkey; ¹¹Rutgers New Jersey Medical School, Newark, NJ; 12Department of Gynecology and Gynecologic Oncology, Comprehensive Cancer Center, Medical University of Vienna, Vienna, Austria: Surgery and Cancer - West London Gynecological Cancer Center, IRDB, Department of Gut, Metabolism & Reproduction-Surgery & Cancer, Imperial Colpartment of Gut, Metabolism & Reproduction-Surgery & Cancer, Imperial College London, London, United Kingdom; ¹⁴Imperial Healthcare NHS Trust, Queen Charlotte's & Chelsea Hospital West London Gynaecological Cancer Centre, London, United Kingdom; ¹⁵Clinic for Obstetrics and Gynecology, University Clinical Center of Serbia, Belgrade, Serbia; ¹⁶Clinical Research Unit, Institut Bergonie, Bordeaux, France; ¹⁷Diagnostic and Research Institute of Pathology, Medical University of Graz, Graz, Austria; ¹⁸Department of Obstetrics and Gynaecology, University of Graz, Graz, Graz, Austria; ¹⁹Department of Obstetrics and Gynaecology. necology, Medical University of Graz, Graz, Austria; 19 Department of Gynecology, Hamburg-Eppendorf University Medical Center, Hamburg, Germany; Dysplasia Center Hamburg; Jerusalem Hospital Hamburg, Hamburg, Germany; ²¹Department of Obstetrics and Gynaecology Rīga Stradin,š University, Riga, Latvia; and ²²Department of Obstetrics & Gynecology, University of Iowa, Iowa City, IA Vesna Kesic: http://orcid.org/0000-0002-3513-7192; Mario Preti: http://

orcid.org/0000-0002-1573-3114; Pedro Vieira-Baptista: http://orcid.org/0000-0001-5335-6770; Cyrus Chargari: http://orcid.org/0000-0003-0119-3695; Murat Gultekin: http://orcid.org/0000-0002-4221-4459; François Planchamp: http://orcid.org/0000-0002-8709-0410.

The present document was developed by ESGO, ISSVD, ECSVD and EFC and is published in the *International Journal of Gynecological Cancer* and the *Journal of Lower Genital Tract Disease*.

The development group (including all authors) is collectively responsible for the decision to submit for publication. All authors contributed to manuscript drafting under the lead of V.K. All contributors have actively given personal input, reviewed the manuscript, and have given final approval before submission. M.K. and S.R. independently reviewed the final manuscript.

The authors have not declared a specific grant for this research from any funding agency in the public, commercial, or not-for-profit sectors.

The authors have declared they have no conflicts of interest.

Consent was obtained directly from patient(s).

Ethics approval not applicable. Not commissioned; externally peer reviewed.

Supplemental digital content is available for this article. Direct URL citations appear in the printed text and are provided in the HTML and PDF versions of this article on the journal's Web site (www.jlgtd.com).

Correspondence to Professor Vesna Kesic, Medical Faculty, University of Belgrade; Clinic of Obstetrics and Gynecology, University Clinical Center of Serbia, Belgrade, 11000, Serbia, E-mail: vekt/@mts.rs

of Serbia, Belgrade 11000, Serbia. E-mail: vek1@mts.rs
Copyright © 2023 ESGO, ISSVD, EFC, ECSVD. Published by Wolters Kluwer
Health, Inc. on behalf of the ASCCP. This is an open access article distributed under the Creative Commons Attribution License 4.0 (CCBY), which
permits unrestricted use, distribution, and reproduction in any medium, provided the original work is properly cited.

This article has been co-published with permission in *Journal of Lower Genital Tract Disease* and *International Journal of Gynecological Cancer*.
© 2023 ESGO, ISSVD, EFC, ECSVD. Published by Wolters Kluwer Health, Inc. on behalf of the ASCCP and by BMJ on behalf of IJGC. Re-use permitted under CC BY. The articles are identical except for minor stylistic and spelling differences in keeping with each journal's style. Either citation can be used when citing this article.

DOI: 10.1097/LGT.00000000000000732

the utmost importance. The first evaluation should be performed at 6 months with cytology and an HPV test during 2 years and annually thereafter. The implementation of vaccination against HPV infection is expected to contribute to the prevention of VaIN and thus cancer of the vagina. The effects of treatment can have an impact on quality of life and result in psychological and psychosexual issues which should be addressed. Patients with VaIN need clear and up-to-date information on a range of treatment options including risks and benefits, as well as the need for follow-up and the risk of recurrence.

(J Low Genit Tract Dis 2023;27: 131–145)

BACKGROUND

Vaginal intraepithelial neoplasia (VaIN) is difficult to diagnose and manage and has substantial potential to evolve to invasive cancer. It is a rare disease, but as some patients are at increased risk, knowledge of the epidemiology, natural history, diagnosis, and treatment of VaIN is highly important for prevention of invasive vaginal cancer.

The European Society of Gynaecological Oncology (ESGO), the International Society for the Study of Vulvovaginal Disease (ISSVD), the European Federation for Colposcopy (EFC), and the European College for the Study of Vulval Disease (ECSVD) are leading international societies among gynecologists, pathologists, dermatologists, and other related disciplines. ESGO, ISSVD, EFC, and ECSVD have agreed to collaborate in order to produce a consensus statement on the management of pre-invasive vulvar and vaginal lesions. A consensus statement on the management of pre-invasive vulvar disease has been published already. This consensus statement focuses on the management of VaIN. The statement was accepted when consensus of at least two thirds of experts was achieved.

METHODS

The ESGO, ISSVD, EFC, and ECSVD Executive Councils nominated specialists among their members, whose expertise in improving the quality of care for patients with vaginal pre-invasive lesions has been previously confirmed. Five residents were invited to summarize the evidence available. Two external experts, internationally acknowledged for their research in vaginal pre-invasive lesions, were invited to review the final manuscript, before submission and external peer review.

A systematic literature review of the studies published from January 2000 to April 2022 was carried out using the MEDLINE database. Search indexing terms and criteria are listed in an additional file (see Supplemental Digital Content 1, https://dx.doi.org/10.1136/ijgc-2022-004213). Priority was given to high-quality systematic reviews, meta-analyses, and randomized controlled trials. The search strategy excluded editorials, case reports, letters, and *in vitro* studies.

A total of 97 articles were retrieved dealing with VaIN. Data extraction was performed for all the articles on treatment by two independent teams with double-checking to ensure completeness. Tables with the most relevant clinical outcomes of 54 studies related to the treatment of VaIN were completed and summarized in the text (see Supplemental Digital Content 2, https://dx.doi. org/10.1136/ijge-2022-004213). The other sections of this paper were drafted by one or more authors, with an independent literature search. A consensus was achieved between all the authors concerning the final version of the document.

Evidence-based consensus statements were also developed on the management of patients with VaIN, chaired by Vesna Kesic. The chair was responsible for drafting corresponding preliminary statements based on the review of the relevant literature (residents assisted in preparing data extraction and analyses: F.B., N.G., B.E.E., B.E.T.). These were then sent to the group of selected specialists. A first round of binary voting (agree/disagree) was

carried out for each potential statement. The participants took part in each vote, but they were permitted to abstain from voting if they felt they had insufficient expertise to agree/disagree with the statement or if they had a conflict of interest that could be considered to influence their vote. The voters had the opportunity to provide comments/suggestions with their votes. The chairs then discussed the results of this first round of voting and revised the statements if necessary. The voting results and the revised version of the statements were again sent to the whole group and another round of binary voting was organized, according to the same rules, to allow the whole group to evaluate the revised version of the statements. The statements were finalized based on the results of this second round of voting. The group achieved consensus on 13 statements. One of the authors (F.P.) provided the methodology support for the entire process and did not participate in voting for statements.

Two external independent reviewers, internationally acknowledged for their research in VaIN, reviewed the final manuscript (M.K., S.R.).

Given the characteristics of this study, no ethical approval was considered necessary.

Evolution of Terminology and Classifications

In 2012, the Lower Anogenital Squamous Terminology (LAST) Project recommended a uniform two-tiered terminology for human papillomavirus (HPV)-associated squamous intraepithelial lesions (SIL) across all anogenital tract organs.² It distinguishes between low-grade SIL (LSIL) and high-grade SIL (HSIL). The World Health Organization (WHO) 2020 terminology for precancerous lesions of the vagina parallels that of other organs of the female genital tract. SIL is the preferred terminology, accompanied by a synonymous use of the three-tiered system of intraepithelial neoplasia. LSIL encompasses HPV infection and VaIN 1, while HSIL includes VaIN 2 and VaIN 3. A very small percentage of invasive squamous cell carcinomas of the cervix and vagina may develop independent of an HPV infection.3,4 The current WHO classification from 2020 has not included HPV-independent cervical and vaginal cancer precursor lesions due to lack of citable publications at the time of publication.⁵

Colposcopic Terminology

Although the use of the colposcope is essential for the diagnosis of VaIN, the first colposcopic terminology of the vagina was published in 2011 by the International Federation for Cervical Pathology and Colposcopy (IFCPC)⁶ (Table 1).

This nomenclature provides a standardized pattern recognition and interpretation. Furthermore, it distinguishes type 1 (minor) and type 2 (major) findings. Atypical and fragile vessels and lesions with an irregular surface and ulceration are suspicious for invasive disease. The reliability of the 2011 IFCPC vaginal colposcopic terminology is between 69.2% and 82.5%.^{7–9}

To increase the reliability of the pre-biopsy colposcopic diagnosis, investigators proposed to add a micropapillary pattern category^{8,9} and negative Lugol's iodine solution test (Schiller's iodine test)^{10,11} to the abnormal colposcopic findings. A course of local estrogen therapy is given to post-menopausal women, as it may help to distinguish between benign mimics of atrophy and true pre-neoplastic changes.¹²

In contrast to the cervical colposcopic terminology, the consistency between colposcopic patterns of VaIN and histopathology has been reported to be less accurate, with the vaginal histopathology frequently being worse than what was anticipated by the colposcopic impression. ^{12,13}

Epidemiology and Etiology of ValN

VaIN (vaginal SIL) is a rare entity, accounting for only 0.4% of the female lower genital tract premalignant lesions. With an

TABLE 1. 2011 IFCPC Clinical/Colposcopic Terminology of the Vagina

General assessment Adequate or inadequate for the reason (ie, inflammation, bleeding, scar) Transformation zone Normal colposcopic findings Squamous epithelium: Mature Atrophic Abnormal colposcopic findings General principles Upper third/lower two-thirds, anterior/posterior/lateral (right or left) Grade 1 (minor) Thin aceto-white epithelium, fine punctuation, fine mosaic Grade 2 (major) Dense aceto-white epithelium, coarse punctuation, coarse mosaic Suspicious for invasion Atypical vessels Additional signs: fragile vessels, irregular surface, exophytic lesion, necrosis, ulceration (necrotic), tumor/gross neoplasm Non-specific Columnar epithelium (adenosis) lesion staining by Lugol's solution (Schiller's test): stained/non-stained, leukoplakia Miscellaneous findings Erosion (traumatic), condyloma, polyp, cyst, endometriosis, inflammation,

Adapted from Bornstein et al.6

IFCPC, International Federation for Cervical Pathology and Colposcopy.

incidence of 0.2 to 2 per 100 000 women/year^{14–17} it is approximately 100 times less frequent than cervical intraepithelial neoplasia (CIN/SIL of the cervix).^{18,19} Despite a relatively stable incidence of vaginal cancers, the incidence rate of precursor lesions seems to have increased.^{20,21} This may be due to an improvement in the screening methods, as well as increased awareness of the condition.

The age-specific incidence rate of high-grade VaIN increases with advancing age until 70–79 years (1.5 per 100 000 woman years), after which it slightly declines. The incidence rate of high-grade vaginal lesions (VaIN 2/3; HSIL) was relatively stable during the total 20-year period but decreased significantly by nearly 16% per year among the youngest individuals (<30 years) in the period following licensure of the HPV vaccine.²²

HPV Infection and Oncogenesis

The large majority of vaginal neoplasms are HPV-associated squamous cell carcinomas that develop through VaIN (vaginal SIL). Low grade lesions of the vagina (VaIN 1; vaginal LSIL) are associated with both low-risk and high-risk HPV genotypes. In vaginal high-grade lesions (VaIN 2/3; vaginal HSIL), the most common genotypes involved are: HPV 16, HPV 33, and HPV 45. Individuals with risk factors for persistent HPV infection (eg, smoking, immunosuppression, HIV infection, history of cervical HSIL) have an increased risk for vaginal precancerous lesions and cancer, ^{24–27} as well as vulvar, perianal, and anal lesions. The reported progression rate of VaIN towards invasive squamous cancer ranges between 2% and 7%. ^{27–29}

Vaginal precancer/cancer is also known to occur more frequently in patients with a history of pelvic radiation for other malignancies, such as cervical or endometrial cancer.³⁰ The mechanism of HPV-independent carcinogenesis of the vagina is unknown.⁵ Vaginal adenosis may be the origin of the rare entities of vaginal adenoma and adenocarcinoma.³¹

Genetics of ValN

Little is known about the genetic risk factors for VaIN and vaginal cancer. Based on the current studies, no gene mutations associated with hereditary forms of vaginal cancer have been identified.

The persistence, progression, or regression of the HPV-induced lesions may depend, among other factors, on the host heritable im-

mune response.³² Genetic factors may influence the susceptibility to cervical high-risk HPV (hr-HPV) infection.^{33,34} There are no specific studies of this kind concerning VaIN, but it is likely to be similar to what is known for the cervix.

Over the last three decades, numerous studies on gene association, using either the candidate gene approach or genome-wide association studies (GWAS), have been conducted in an attempt to identify genetic factors associated with persistent HPV infection and cancer development. It is suggested that a disruption in the apoptotic and immune function pathways plays a key role in the susceptibility to HPV-associated cancers. Epigenetic and in particular differential methylation events substantially contribute to the regulation of the papillomavirus life cycle. Methylated genes (CpG sites for cell adhesion molecule 1 (CADM1)), T-lymphocyte maturation associated protein (MAL), and the microRNA 124–2 (miR124-2) appeared to be promising biomarkers in HPV-related CIN. As indicative of underlying biological changes, they might become useful as markers of neoplastic transformation at other lower genital tract sites.

Vaginal Microbiome

vaginal stenosis, congenital transformation zone

Stability and composition of the vaginal microbiome plays an important role in determining host innate immune response and susceptibility to infections, including HPV. Depletion of Lactobacillus species has been associated with the presence of hr-HPV infection and increases with disease severity. 39-43 The rate of a Lactobacillus-depleted microbiome is only 10% in healthy individuals, while this increases two-, three- and four-fold in patients with CIN 1 (LSIL of the cervix), CIN 2/3 (HSIL of the cervix) and invasive cervical cancer, respectively. 40,44,45 Furthermore, Lactobacillus depletion has been found to be associated with CIN progression or regression. 46 This high diversity microbiome persists after surgical excision of CIN and HPV clearance, suggesting that this microenvironment may contribute to the susceptibility to HPV and is not caused by the infection.⁴⁷ Similarly, patients with VaIN have increased abundance of several bacterial vaginosis-related bacteria. 44

Potential mechanisms of vaginal microbiome influence are through changes in vaginal pH, bacteriocin production, mucosal disruption and epithelial integrity, oxidative stress, and effects on cellular targets such as p53, pRB, and survivin, synergistically with HPV. Future research on vaginal microbiota may reveal new important information for understanding the onset and biological behavior of VaIN.

Cytology, Histopathology, and Immunochemistry

While cytology can be helpful in the detection of vaginal pre-invasive lesions, in the individual who still has a cervix, the finding of dysplastic squamous cells, or metaplastic or glandular cells, does not necessarily indicate a diagnosis of VaIN or adenosis, as cervical contamination is possible. Thus, cytology is not considered a primary screening modality for these conditions. Vaginal cytology may also be utilized after therapy for follow-up of a treated vaginal lesion, as well as for follow-up of cervical pre-invasive and invasive disease in a patient who had a hysterectomy.

Immunohistochemistry is a useful tool for distinguishing between different types of vaginal pre-invasive lesions (Table 2).

High-grade VaIN (VaIN 2/3, vaginal HSIL) is most often found in association with previous or current cervical neoplasia, ⁴ and is cytologically and histologically identical to that of the vulva and cervix. Cytology focuses on increased nuclear to cytoplasmic ratio with irregular hyperchromatic nuclei. Histology shows maturation abnormality of the squamous epithelium at least two-thirds of the way up from the basement membrane. As in vulvar and cervical HSIL, the neoplastic cells have hyperchromatic irregular nuclei, and mitotic figures are often seen. p16 block positivity is an indicator of transforming hr-HPV infection and can be used to distinguish HSIL from its mimics, although LSIL is occasionally associated with hr-HPV and might show block positivity. Ki-67 immunohistochemistry will distinguish SIL from non-SIL, by extending above the basal layer, but this staining pattern will not distinguish LSIL from HSIL. Neither LAST² nor the 2018 International Federation of Gynecology and Obstetrics (FIGO) staging for vaginal cancer describes criteria for a superficially invasive lesion.

Clinical Aspects

Vaginal intraepithelial neoplasia is an underdiagnosed disease. Due to the absence of symptoms, it is more often diagnosed after a positive cervical cytology and/or HPV test in the absence of cervical intraepithelial neoplasia on colposcopy and/or biopsy, or during follow-up of patients previously treated for cervical disease.

Individuals at higher risk for development of VaIN are those:

With a history of cervical cancer or cervical HSIL^{51,52}

- Who had a hysterectomy for cervical HSIL⁵³
- Who had previous irradiation for gynecological cancer³⁰
- Immunosuppressed individuals⁵
- Post-menopausal individuals⁵¹
- Diethylstilbestrol (DES) exposed patients.⁵⁵

Cytology. Most vaginal lesions are diagnosed as a result of an abnormal cervical screening test. Individuals who have a positive cytology in the absence of cervical pathology should be surveyed for the presence of vaginal lesions. Cytology is sensitive (67.5–76.2%) and more reliable than colposcopy for detecting vaginal lesions. ⁵⁶ When combined with hr-HPV tests, it can improve detection accuracy up to 95%. ⁵⁷

Colposcopic Assessment of the Vagina. There is often no gross identifiable lesion in the vagina during visual inspection. Therefore, the examination of the vagina using a colposcope is essential. It requires not only the usual application of 5% acetic acid, it must include the complete visualization of the vaginal walls and folds. The vaginal folds make it difficult to detect all suspicious areas because the lesions may be hidden between the mucosal folds of the vagina and between the cervix and vaginal fornices (Figure 1). When undertaking examination, it is important to rotate the speculum with the blades opened through 360 grades.

Colposcopic assessment of the vagina is complicated by several problems:

- The field to be examined is large
- It is difficult to see most of the changes at a right angle
- The colposcopic patterns can be less specific than in the cervix
- Following hysterectomy, affected areas may not be readily visible at the oversewn vaginal vault including the lateral 'dog-ears'
- Pre-invasive disease is often multifocal
- It is important to differentiate LSIL from truly premalignant lesions (HSIL) to avoid overtreatment.

After the application of acetic acid, vaginal HSIL is usually aceto-white with sharp borders and a granular surface appearance. Occasionally, a punctation pattern can be seen. Mosaic or keratosis are rarely found (Figure 2).

Similar to other sites, atypical and fragile vessels, and lesions with an irregular surface and ulceration, are suspicious for invasive disease⁵⁸ (Figure 3).

TABLE 2. Immunohistochemistry in Vaginal Pre-invasive Lesions

Lesion	Histochemistry/immunohistochemistry	Comment
HSIL (VaIN 2/3)	p16 block positivity, Ki-67 extends above basal layers through the entire epithelium. p63 and p40 will confirm squamous origin, if in doubt	Ki-67 will stain above the basal layers in LSIL as well and cannot be used to distinguish LSIL from HSIL. p16 is more useful in this distinction.
Adenosis	Mucicarmine or periodic acid shift (PAS reaction) with and without diastase will highlight mucin producing cells	
Pagetoid spread of urothelial intraepithelial neoplasia	Positive cytokeratin 7, cytokeratin 20, p63, and GATA3 staining 149 and uroplakin 150	Exceptionally rare
Paget disease	Cells are positive for PAS-D, mucicarmine, CK 7, GCDFP-15, GATA3 ¹⁵¹	Exceptionally rare. Stains to distinguish secondary Paget disease of urothelial (including uroplakin ¹⁵⁰) or anorectal origin (including CDX-2, CK20 ¹⁵²) should be considered in appropriate cases
Melanoma in situ	Positivity for s100, Melan-A, and HMB 45 ¹⁵³	Exceptionally rare. A panel to distinguish melanoma <i>in situ</i> from Paget disease can be helpful

HSIL, high-grade squamous intraepithelial lesions; LSIL, low-grade squamous intraepithelial lesions; VaIN, vaginal intraepithelial neoplasia.

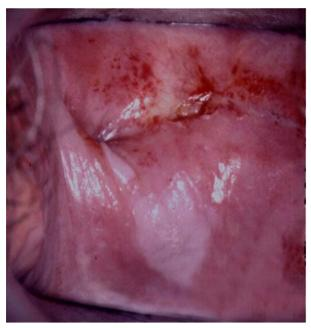

FIGURE 1. ValN 3 (vaginal HSIL) on the posterior vaginal wall and between folds of the vaginal cuff. HSIL, high-grade squamous intraepithelial lesions; ValN, vaginal intraepithelial neoplasia.

The application of Lugol's iodine solution (Schiller's test) is important in colposcopy of the vagina. Colposcopically, VaIN may present as iodine-negative epithelium only, similar to what is observed on the cervix in some cases⁵⁸ (Figure 4). In post-menopausal patients with a marked atrophy of the vaginal mucosa the interpretation of Schiller's iodine test may be difficult. The application of a topical estrogen for up to 3–4 weeks before the exam is recommended.

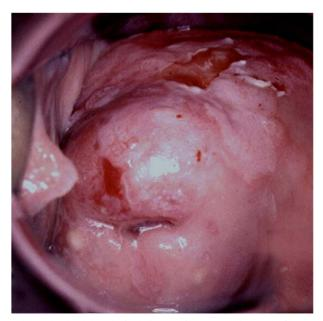

FIGURE 2. CIN3 (cervical HSIL) extending to anterior vaginal wall (ValN 3/vaginal HSIL). CIN, cervical intraepithelial neoplasia; HSIL, high-grade squamous intraepithelial lesions; ValN, vaginal intraepithelial neoplasia.

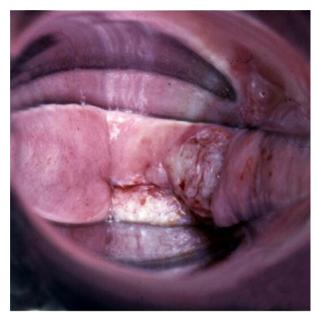

FIGURE 3. Invasive cancer at vaginal cuff after hysterectomy for cervical HSIL. HSIL, high-grade squamous intraepithelial lesions.

Histology obtained by biopsy is the gold standard for the diagnosis. The 2020 WHO classification is used to determine the treatment.⁵

Management

There is no unanimous agreement on which is the best method of the treatment of VaIN. Treatment should be individualized, based on characteristics of each patient, disease, and previous therapeutic procedures. The choice of the treatment depends on:

- Patient characteristics (age, parity, immune status, sexual activity)
- Type of the lesion (severity and site of the lesion, extent of the disease, multicentricity)
- Previous treatment (treatment of VaIN, hysterectomy for HSIL of the cervix, previous irradiation).

Vaginal atrophy may create diagnostic difficulties related to colposcopic assessment and may be the cause of overreading of vaginal cytology. Therefore, histological confirmation of vaginal neoplasia is necessary before treatment planning.

Low grade lesions of the vagina (HPV changes/VaIN 1; vaginal LSIL) are considered expressions of HPV infection with a low risk for progression and a high potential for spontaneous regression. Studies including the observational approach of VaIN 1 have shown that it spontaneously regressed without treatment in 48.8–88% of cases. ^{57,59–62} Lesions not associated with HSIL of the cervix or vulva tend to have higher spontaneous regression (91%) than those associated with cervical or vulvar HSIL (67%), suggesting different biologic behavior. ⁶¹

There is evidence that treatment does not lead to better clinical outcomes in patients with VaIN 1.⁶³ As such, low grade lesions can be safely managed by observation.⁶⁴ Continuous surveillance is warranted due to the frequent emergence of recurrence even after treatment with laser or excision (24.3% and 22.2%, respectively).⁵⁹

High-grade lesions of the vagina (VaIN 2/3; vaginal HSIL) have premalignant potential and should be treated. Studies of patients with HSIL of the vagina who were monitored without any

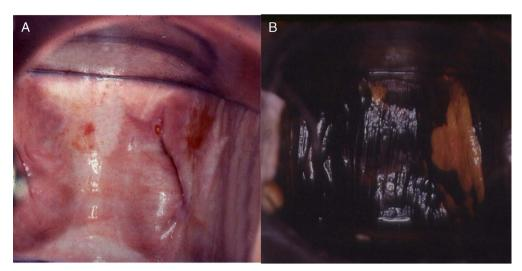

FIGURE 4. ValN 3 (vaginal HSIL) (A) after the application of acetic acid, and (B) after staining with Lugol's solution. HSIL, high-grade squamous intraepithelial lesions; ValN, vaginal intraepithelial neoplasia.

treatment reported progression to invasive cancer ranging from $9\%^{61}$ to 50% of cases. 65

A wide spectrum of modalities has been used to treat VaIN. Traditional methods, vaginectomy and vaginal irradiation, are nowadays used only in highly selected cases of extensive and persistent disease. Both treatments cause significant morbidity that greatly worsen the quality of life. ¹⁴ More conservative options such as local excision, laser ablation, and medical therapy with topical agents are useful as first line treatments, especially in young patients and for multifocal disease. Conservative treatment aims to ensure maintenance of the functional anatomic structure, preserving the elasticity, capacity, and extension of the vagina. Each treatment modality has advantages and disadvantages to be discussed with the individual patient.

Surgical Interventions

Surgical methods used for treatment of VaIN include both excisional and ablative techniques. Cold knife, carbon dioxide (CO₂) laser, cavitational ultrasonic surgical aspiration, and electrosurgical loop excision are usually used for excision, while CO₂ laser vaporization, photodynamic therapy, and electrocoagulation (fulguration) have an ablative effect.

Excisional Methods. Excisional methods are preferred because they provide a specimen for a complete histopathological diagnosis and permit the identification of underlying invasive cancer. Pre-operative colposcopic assessment of the vagina to identify the extent of VaIN should be done to ensure adequate excision and avoid residual disease. The uneven surface of the vagina makes it difficult to accurately assess the length of surrounding tissue to be removed.

Wide local excision is associated with the lowest risk of recurrence, but it is limited in applicability because SIL of the vagina is frequently multifocal. The reported residual disease rate after excision ranges from 8.6%⁶⁶ to 18.9%.⁶⁷

The success rate after surgical excision of VaIN is high, ranging between 66% and 81%. In a study of 35 patients with VaIN 3 treated by wide local excision, 23 patients (66%) were free from disease at a median follow-up of 44 months. 66 More recently, a study exploring the outcome of 'vaginal stripping' in VaIN 3 found that 90 out of 111 (81%) patients were disease-free after a median follow-up of 76 months. The vaginal stripping procedure was performed as the combination of sharp and blunt dissection used for

en bloc removal of the mucosa of the upper vagina, followed by cauterization to achieve hemostasis. Apart from short-term complications such as hemorrhage or infection evidenced in 4% of patients, ⁶⁷ this procedure may result in other complications which include shortening or stenosis of the vagina.

CO₂ laser therapy is used for both local tissue excision and ablation. This method enables easier treatment of multifocal disease with limited morbidity. Pain and bleeding are the most frequent complications. In a large retrospective series of 128 cases of VaIN 3 treated with CO₂ laser excision only, the overall rate of complication was 7.8% (mostly vaginal bleeding). There was only one (0.8%) major complication (vaginal vault perforation).⁶⁸ Laser excision is usually combined with other modalities for treatment of VaIN. Laser excision should be performed only by expert specialists to avoid tissue damage and intra-/post-operative complications.¹⁷

Partial upper vaginectomy is considered the treatment of choice in high-grade VaIN (vaginal HSIL) at the apical part or in the region of the vaginal cuff scar.⁶⁹ In cases of multifocal lesions or those that involve the lower one-third of the vagina, upper vaginectomy can be combined with laser vaporization.⁷⁰

In a retrospective review of 33 patients with VaIN 2/VaIN 3 extending between 20–100% of the vaginal surface treated by single laser skinning vaginectomy, Luyten et al achieved a cure rate of 87.0%. The vaginal epithelium, including all lesions, was excised in one piece with a depth of 2–3 mm. No serious adverse events related to the procedure were recorded. After follow-up of 23 patients for at least 12 months, moderate shortening of the vagina was observed in two patients and another two required treatment of vaginal strictures. ⁷¹

Similar cure rates were reported in two studies of patients who underwent partial (upper) vaginectomy for VaIN 3, 84% and 88%, respectively. Post-operative complications ranged from none to 3.5%.

Total vaginectomy is not an advisable procedure because it makes sexual intercourse impossible and thus it must be reserved for exceptional cases, when the spread of recurrent lesions cannot otherwise be managed or in cases of a short vagina post-hysterectomy. The complications of total vaginectomy could be decreased with adequate patient selection and meticulous surgical procedure.⁷³

Cavitational ultrasonic surgical aspiration (CUSA) is a safe and effective option for VaIN, with effectiveness similar to classical surgery. Ultrasonic surgery allows exact removal of epidermal or mucosal lesions without thermal or mechanical damage to the surrounding structures or underlying stroma. It is a minimally-invasive procedure which requires general or spinal anesthesia. However, CUSA requires expensive equipment, training, and is not available in most settings.

After a median follow-up period of 4.5 years, the cure rate in 92 patients who underwent CUSA for VaIN was 80.4%.⁷⁴ There are no reports of adverse effects in patients treated with CUSA.

In a study involving 46 patients treated with CUSA for recurrent disease, a significantly greater proportion of those who were treated with CUSA had no further recurrence (52%) compared with patients treated with other methods (9%) (p<0.001).⁷⁵ Similar effectiveness was reported for the treatment of recurrent disease (50%).⁷⁴

The loop electrosurgical excision procedure is not a treatment of choice for vaginal lesions due to the difficulty in controlling the depth of excision. Deep necrosis is reported as one of the possible late complications.⁷⁶

Still, the loop electrosurgical excision procedure has been reported in treating upper vaginal vault VaIN. ⁷⁷ When the loop electrosurgical excision procedure was used for the treatment of 23 patients with histologically confirmed VaIN (VaIN 1–3) a complete response rate of 86.96% at 12 months of follow-up was reported, while at 24 months of follow-up it was 75%. ⁷⁸ The advantage over knife, laser, or diathermy excision is not clear.

Ablative Methods. The major disadvantage of using ablative methods for the treatment of VaIN is the risk of missing an invasive cancer, since they do not provide tissue specimens for histopathological evaluation. Occult invasive cancer has been reported in 2.6–30% of patients. ^{16,62,67,68,71,79}

Special attention is needed in patients with prior hysterectomy for cervical HSIL extending to the upper vaginal vault scar. In these cases, a buried residual lesion (VaIN or occult cancer) cannot be reached by local ablative treatment (Figure 5).

For this reason, ablation should not be performed if the entire area of abnormal epithelium cannot be visualized or if there is any

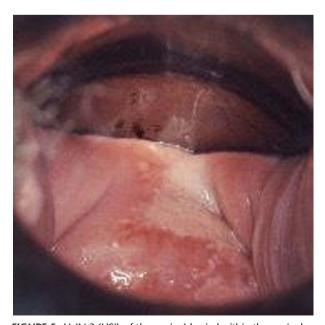

FIGURE 5. VaIN 3 (HSIL of the vagina) buried within the vaginal cuff. HSIL, high-grade squamous intraepithelial lesions; VaIN, vaginal intraepithelial neoplasia.

suspicion of invasion on colposcopic assessment, with multiple biopsies recommended before ablation to rule out an invasion.

When using ablative techniques an attempt should be made to achieve a depth of destruction to include epithelium affected by VaIN, because it directly relates with the outcome of the treatment. Exploring the depth of the involved and non-involved vaginal epithelium in 246 patients with VaIN, Cui et al found that the thickness of the lesion was generally <1 mm for patients of all ages, except in rare cases of visible lesions with papillary hyperplasia. The mean thickness of the epithelium involved was 0.4 mm and it did not differ between the grades of VaIN. 80

CO₂ laser vaporization can be performed under local anesthesia. Epithelial destruction to a depth of 1–1.5 mm, including the zone of thermal necrosis, seems to be sufficient to destroy the epithelium containing SIL, without damage to the underlying structures. Larger spot sizes and the superpulse mode are used to avoid deep penetration and the conduction of excessive heat.

Reporting the treatment of 65 patients with all grades of VaIN by laser vaporization, Jentsche et al confirmed relapse of the disease in 57 % cases. ⁸¹ Cure rate in patients treated once with CO₂ laser vaporization for high grade (VaIN 2/3) is between 73.5% ⁵⁹ and 86%. ^{82–84} In a study involving 24 patients with VaIN 3, the lesion was completely eliminated in 17 (70.8%) patients after one session of treatment, and 19 (79.2%) required multiple sessions. ⁸⁵

Disadvantages of laser vaporization include an inability to treat buried vaginal cuff epithelium and technical difficulties in applying the laser to a distorted space within vaginal foldings. Also, expensive equipment, technical support, and surgical expertise are required, which are not easily available in all centers.

Photodynamic therapy (PDT) is an ablative, highly selective, and effective method for treating intraepithelial lesions and HPV lesions of the lower genital organs. It combines a medical and physical approach, which relies on a photosensitizer. The photosensitizer (5-aminolevulinic acid (ALA)) is selectively absorbed by abnormal cells and can be activated by light at a specific wavelength to produce singlet oxygen, which kills the target cells. R6,87 Only mild local adverse reactions were recorded (burning sensation, pain, slight discomfort in the lower abdomen, and increased vaginal discharge), which were bearable and resolved in 3–5 days after treatment. At the end of follow-up, both the cervix and the vagina of all patients had maintained their integrity with regards to anatomical structure and function.

Evaluation of the efficacy and safety of ALA-PDT for treatment of hr-HPV-positive patients diagnosed with VaIN showed complete remission rates ranging between 88.64% and 90.9%. 86,88,89 The HPV clearance rate ranged from 38.1%89 to 60.98% and 67.1% at 12 months of follow-up. 86,88

Electrocoagulation (fulguration) has also been used in the therapy of VaIN. Diathermy can reach and control the desired depth of ablation of 1.5 mm. However, it is less precise than laser.

A retrospective study of 184 patients with VaIN whose main treatment was electrofulguration with focal resection showed a primary remission rate of 87.62%. ⁹⁰ It was also safe, with few complications. Some patients complained of discomfort after surgery.

Plasma energy ablation is an ablative technique which vaporizes tissues, similarly to CO₂ laser ablation, with advantages in terms of safety and the need for training and expertise. Kinetic and thermal energy generated by this technology can dissect, vaporize, and coagulate tissue, in the same manner as the CO₂ laser. In contrast with laser, the energy transferred with plasma ablation decreases rapidly with increased distance of the handpiece to the tissue, significantly reducing the risk of both fire and retinal injury.

After a median follow-up of 29.3 months of 41 patients treated for vulvar or vaginal HSIL, a similar rate of complications

(4.8% vs 9.5%) and recurrence rates (33.3% vs 28.6%) were reported in the plasma and laser ablation groups. ⁹¹ Plasma energy ablation is considered a viable alternative to CO_2 laser ablation, which may be particularly important in countries with limited access to the latter.

Finally, proper selection of patients, but also the skills of the surgeon, have a significant influence on the outcome. ^{62,92}

Medical Therapy

Topical application of therapeutic agents has the advantage of treating the entire vaginal mucosa with good coverage of multifocal disease and disease in folds and recesses of the vagina. However, local vaginal creams cannot reach buried epithelium in the vaginal cuff scar. Also the effect on the lower vagina may not be consistent when the cream is applied using a standard vaginal applicator. As with ablative methods, prior to medical treatment invasion must be ruled out.

Imiquimod is an immune response modifier that induces cytokines which stimulate the activity of natural killer cells, promotes maturation and activity of Langerhans cells, and increases the effectiveness of T-cell-mediated response. ^{16,93}

Being proved useful in the treatment of vulvar intraepithelial neoplasia, imiquimod has recently gained much interest for the treatment of vaginal lesions. Applied for persistent HPV infection after treatment of cervical or vaginal SIL (VaIN), after a median follow-up of 33.6 months, imiquimod led to cytological/histological regression and negative HPV in 51.4% of the 72 treated patients. ⁹⁴ Of the 26 patients with normal cytology but persistently HPV-positive tests for at least 1 year, a complete regression was achieved in 65.4%. Chen et al reported an even higher clearance rate of HPV: 76.3% of the 76 patients cleared the HPV infection and had a normal cytology following the use of imiquimod cream. ⁹³ In most cases of persistent HPV infection, the severity/grade of VaIN decreased following the use of imiquimod.

A very low dosing regimen of imiquimod 5% cream (0.25 g, once a week for 3 weeks) appeared to be an effective and well-tolerated treatment for low grade VaIN. Thirty-six of 42 (86%) patients from a study by Buck et al achieved clearance of vaginal lesions on completion of the initial course of treatment. After the follow-up for at least 6 months, 92% of patients remained clear of VaIN. 95

Results from a randomized clinical trial showed that vaginal imiquimod appeared to be as effective as laser treatment for the treatment of VaIN. Histological regression was observed in 80% of the cases in the imiquimod arm, 100% in the laser arm, and 67% in the expectant management arm (p=0.628). 96

The most recent systematic review, including 28 patients from five articles and nine cases of VaIN 2/3 treated with imiquimod, reported a pooled complete response rate of 76% and a response rate of 89%, regardless of a history of hysterectomy. The authors concluded that imiquimod seemed effective for treatment of VaIN 2/3. The treatment itself is demanding since it must be carried out at least three times a week for 8 weeks and requires a significant commitment by health professionals. However, self-administered vaginal imiquimod, as used in a randomized prospective study by Tainio et al, appeared to be an acceptable mode of treatment, which would certainly lead to a better compliance from patients ⁹⁶

5-Fluorouracil (5-FU) was considered promising in the local therapy of VaIN. In a study by Fiascone et al, 104 patients with VaIN were treated initially with 5-FU, excision, or laser ablation. Patients who received 5-FU had the highest cure rate (74% compared with 57% and 41%, respectively). An even higher cure rate (81–86%) was shown in another study involving 30 patients treated with 5-FU. On the other hand, there are studies reporting lower cure rates, such as 62.5%. Among patients treated with

5-FU for recurrence of VaIN, 62% did not experience a second recurrence. 98 Although treatment with 5-FU is effective, its local side-effects including vaginal discharge, burning, pain or ulcers may be highly uncomfortable and reduce compliance. Approximately 16% of patients treated with 5-FU reported a side effect, most commonly irritation and dyspareunia. 98

Trichloroacetic acid, a powerful keratolytic agent confirmed to have a therapeutic effect on HPV-induced genital warts, ¹⁰¹ was used in the past in an attempt to treat VaIN. Its use was abandoned as other effective types of treatment have emerged.

Rhodes at al evaluated the effectiveness of intravaginal estrogen therapy as a potential primary treatment modality for VaIN. In a study involving 83 patients with VaIN 1–3 treated by different modalities with or without additional local estrogen, the overall regression rate was 85.5%. In the group of 40 patients treated with intravaginal estrogen only, 90% had regression or cure. ¹⁰² At the same time, 32 patients who underwent treatment with intravaginal estrogen in addition to one or more other treatment modalities experienced regression or cure in 81.3% of cases, while in patients undergoing treatment without intravaginal estrogen, lesions regressed in only 71.4% of cases. ¹⁰²

Radiotherapy

External beam radiotherapy is not indicated for the treatment of VaIN. Brachytherapy is a good option, though it is usually not proposed as the first-line therapy because of the risks of long-term radiation effects. It also compromises the possibility for secondary surgery in case of recurrence and makes the colposcopic examination extremely difficult. Nevertheless, it may be effective for selected patients with VaIN 2/3 whose disease relapsed after conservative therapies or with conservative surgery not being feasible. Both low-dose rate and high-dose rate intracavitary brachytherapy have been used for treatment of VaIN. There is no standardization of dose prescription in VaIN and patients should be referred to expert centers. The common dose prescription is 60 Gy to 5 mm below the surface of the vaginal mucosa, delivered through continuous low dose rate brachytherapy or pulse dose rate brachytherapy. Higher doses may cause significant vaginal fibrosis and stenosis. No studies comparing low-dose rate with high-dose rate have been carried out with respect to outcomes and acute and late toxicities in VaIN. Apparently, no differences exist between these two techniques when used for treatment of vaginal invasive cancers, provided that the total dose is reduced to take into account hypofractionation. 103

In a retrospective study, 28 patients with VaIN were treated by low-dose rate brachytherapy, using a personalized vaginal mold delivering 60 Gy to 5 mm below the vaginal mucosa. After a median follow-up of 41 months, only one 'in field' recurrence occurred, corresponding to a 5- and 10-year local control rate of 93%. ¹⁰⁴ A disease-free survival rate in other studies is similarly high at 86.37–90%. ¹⁰⁵

Brachytherapy for VaIN is usually well tolerated. Reported acute toxicity was minimal. ¹⁰⁶ After a median follow-up of 48 months, 44% of 34 of patients from the series by Song et al had experienced toxicity, predominantly vaginal mucosal reaction. In this series, 27/34 patients had received 40 Gy through eight fractions of 5 Gy high-dose rate, with radiation prescription points ranging from 0 to 5 mm from the surface. ¹⁰⁶ Late consequences of brachytherapy include alterations in vaginal depth and diameter, elasticity, sexual function, and overall quality of life. Zolciah-Swinska et al reported a series of 20 patients who were treated with brachytherapy, in which the most frequent late complications were dyspareunia (35%) and stenosis grades 2–3 (35%). ¹⁰⁵ In another study, after a median follow-up of 77 months, five out of 20 patients experienced G3 toxicity, predominantly

stenosis of the vagina, and one case of G4 toxicity resulting in vaginal ulceration. 107 No second cancers were reported after irradiation for VaIN. 104

The potential sequelae of brachytherapy are to be weighed against the morbidity of total vaginectomy, especially in patients with extensive multifocal HSIL of the vagina (VaIN 2/3). Before brachytherapy treatment, it is mandatory to exclude invasive carcinoma through repeated biopsies and pelvic magnetic resonance imaging, as a primary invasive vaginal cancer would warrant discussing (chemo) radiation plus brachytherapy.

Combination Therapies

In some studies, combination therapies for treatment of VaIN were used. Differences in combinations of treatment modalities, including all grades of VaIN in the analyses and low numbers of patients, make comparison of these studies difficult.

In the past, therapy with 5-FU was combined with microsurgery (so-called chemosurgery), particularly laser vaporization, expecting that the frequency of recurrences would be reduced. This approach nowadays has been abandoned due to its side-effects. ¹⁶

For patients with recurrence of VaIN after surgical treatments, topical imiquimod with careful follow-up seems to be an effective and well-tolerated modality, with no apparent adverse events. 108

Combining electrofulguration and focal resection in the treatment of 184 patients with VaIN, a primary remission rate of 87.62% was achieved. The same effectiveness was shown when combining excisional and medical treatments. 28

Topical ALA-PDT combined with CO_2 laser appeared to be an effective, safe, and well-tolerated treatment for vaginal LSIL and hr-HPV infections. In a study by Yao et al, which included 40 patients with vaginal LSIL and persistent hr-HPV infection, the complete remission rates were 65% in the CO_2 laser group and 85% in the CO_2 laser+PDT group (p>0.05). Remission rates of hr-HPV were 25% in the CO_2 laser group and 95% in the CO_2 laser+PDT group (p<0.05) at 1 year after treatment.

Risk for Recurrence after Treatment of ValN

There is no consensus about the ideal treatment modality for VaIN. Different methods used for the treatment of VaIN, the small number of cases in some studies, combination of all grades of VaIN, and different duration of follow-up contribute to the wide range of reported recurrence rates. There are only a few randomized clinical studies that determined with a greater reliability which of the methods is the most successful for the treatment of VaIN. Therefore, most conclusions are drawn from individual cases series in which different treatment modalities were used.

Patients treated for VaIN are at high risk of developing recurrences. This depends not only on the method used, but on several other factors such as the grade of VaIN, localization, previous treatment, age, and immune status and consequently persistence of HPV infection.

Methods Used for Treatment of VaIN. The choice of the primary treatment might have an impact on further outcomes. ¹¹⁰ A study on a large series of 132 patients with HSIL of the vagina treated by various modalities showed that the overall cure rate for excisional treatments and CO₂ laser ablation was the same (69%). ⁶² Less effective were 5-FU cream, which was curative in 46%, and electrocoagulation diathermy in only 25% of cases.

Comparison of different methods for treatment of vaginal HSIL showed different recurrence/progression rates (topical management 62.5%, laser ablation 26.4%, excision 32.7%, and radiotherapy 0%).⁵⁹ The rates for surgical therapies, both excisional and ablative, were similar with 31% and 33%, respectively.⁶⁵

In general, all excisional methods have similar recurrence rates which range from 7.2–20.8%. ^{67,72,74,83,85,110} When comparing laser ablation and excision, similar local recurrence rates—17.1% in the excision group and 18.6% in the ablation group—were found, leading to the conclusion that the latter seems to be equivalent to excision in terms of long-term effectiveness. ¹¹⁰ Other studies reported higher recurrence rates after laser vaporization (26.5–34%) ^{59,75} and after CUSA (19.6–25%). ^{74,78} Overall, recurrence rates comparing laser with CUSA were similar (25.5% and 24.4%, respectively). ¹¹¹

Recurrence rates are higher (61%) after medical treatment, compared with those after an excisional procedure (25%). Similar results were reported by Sopracordevole et al. ⁷⁹

Recurrence rates after irradiation are low, between $7.28\%^{106}$ and $13.63\%.^{107}$

Severity of VaIN. Although Zeligs et al reported that normalization, persistence, and recurrence rates did not differ by grade of dysplasia or treatment status, ⁶⁰ Lin et al found that severity of VaIN was the only significant independent predictor of persistence/recurrence (OR 3.5, 95% CI 1.1 to 11.6, p=0.038). ⁹⁴

In a large group of 576 patients with any grade of vaginal SIL, Kim et al noted spontaneous regression after observation in 48.8% of the patients with vaginal LSIL, compared with 46.2% in the vaginal HSIL patients. ⁵⁹ Patients with VaIN 2 who underwent treatment experienced recurrence or progression in 36.8% of cases, ⁵⁹ not much different from patients treated for VaIN 3 (38.5%). ⁵⁷ In another study among 131 patients, a relapse occurred in 15.26% of the patients with VaIN 3 and in only 3.05% of those with VaIN 2. ¹¹²

Localization of the Lesion. Multifocal disease poses a treatment challenge. It has been shown that multifocal disease relapses more frequently (57%) than unifocal disease (43%). 92

As the main risk factor for recurrence, HSIL (VaIN 2/3) in the vaginal vault was identified. Among 52 patients managed with laser ablation (28 patients) and upper vaginectomy (24 patients), cure rates of 68% and 80%, respectively, were achieved. The rate of failure of laser treatment in the hysterectomized group was twice that seen after upper vaginectomy (46% vs 20%). 92

Previous Treatment. In a retrospective study of 118 patients with VaIN, Yu et al concluded that VaIN grade 2/3 and VaIN associated with CIN or cervical cancer are more likely to recur and progress to invasive cancer. ¹¹³ Analysis of the medical history of 39 patients treated for VaIN with laser vaporization showed that patients diagnosed with VaIN after hysterectomy for high-grade CIN had a significantly higher success rate after the first episode of the treatment than patients who were previously treated for invasive cervical cancer (46.2% vs 0.0%). ⁸² In a multivariate analysis of 375 patients who underwent hysterectomy and had a diagnosis of VaIN, it was shown that being aged over 50 was the only independent risk factor for recurrence of VaIN. ⁵⁹

Persistence of HPV Infection. One of the variables independently associated with a second recurrence is the persistent infection of HPV 16 or 18 (HR 3.87, 95% CI 1.15 to 13.0, p=0.028). High risk-HPV-positive VaIN was significantly more likely to relapse than hr-HPV-negative VaIN (p=0.005). There was also no significant influence in the relapse rate by VaIN grading, simultaneous CIN or vulvar intraepithelial neoplasia, previous therapy, or history of hysterectomy. In a retrospective review of 389 patients, those who underwent primary laser therapy, brachytherapy, or vaginectomy experienced high rates of remission in histopathologic follow-up (73.7%, 71.4%, and 100%, respectively)

and similar rates of hr-HPV clearance (52.6%, 57.1%, and 50.0%, respectively). 114

Laser vaporization appears not to be effective in eliminating HPV infection. After laser vaporization, HPV infection persisted in 61.8–89% of patients. ^{82,96} In a study by Tanio et al, HPV clearance was significantly higher in the imiquimod arm (63%) than in the laser arm (11%) or in the expectant management arm (17%). ⁹⁶ HPV clearance rates after ALA-PDT treatment range from 38.1% ⁸⁹ to 60.98% and 67.1% at 12 months follow-up. ^{86,88}

Progression to Invasive Cancer

The risk of VaIN progression to invasive vaginal cancer is not negligible. Invasive cancer after treatment of vaginal HSIL (VaIN 2/3) was reported to be 3.2% to 5.8% with a mean time interval from treatment to progression of 54.6 to 61 months. 59,79 Jentsche et al reported that 6% of 65 patients with VaIN had developed vaginal cancer. All were hr-HPV-positive and all primarily had VaIN 3.81

In patients with VaIN 3 the rate of progression to invasive disease was significantly higher when compared with patients with VaIN 2 (15.4% vs 1.4%, p<0.0001). In other studies, even higher rates of progression of vaginal HSIL to invasive cancer were noted, ranging from 17% to 20%. 66,115

Follow-up and Surveillance Protocols

Similar to other HPV-related diseases, management of VaIN requires long-term follow-up, irrespective of the treatment modality, due to the risk of recurrence and progression to invasive squamous cell carcinoma, especially among those with VaIN 2 and VaIN 3 and prior hysterectomy for HPV-related disease. ^{17,63}

There is no consensus regarding the most adequate followup, following the treatment of vaginal SIL. There are varied follow-up practices in different centers. In general, it has been suggested to carry out follow-up schedules similar to those used for CIN. A negative HPV test and cytology (co-testing) can be considered a test of cure.

For follow-up of vaginal LSIL (VaIN 1) co-testing at 12 months is recommended. Given the high negative predictive value of HPV testing, only one co-test is needed. If only cytology is used it should be repeated at 12 months, two times. In case of a negative co-test or repeated cytology, further screening may be stopped. Patients with positive tests should be referred for colposcopy. For patients with persistent LSIL/VaIN 1 beyond 2 years without previous HSIL or cancer, it would be reasonable to extend the screening interval to every 2 to 3 years.

The meta-analysis of prevalence and type distribution of HPV in carcinoma and intraepithelial neoplasia of the vulva, vagina, and anus showed that HPV 6 and 11 were common in LSIL of the vulva and anus, but not in the vagina. ¹¹⁶ In VaIN 1, HPV 16 predominated (23.4%), but a broad range of other HPV genotypes was detected, notably HPV 56 (11.0%) and 51 (8.8%). These results make the HPV test a useful addition to the follow-up of VaIN 1.

The first test after treatment of high-grade lesions of the vagina (VaIN 2/3) should be performed at 6 months with cytology and an HPV test, in order to avoid confusion with reparative phenomena. If there is a complete response to therapy and no new lesions at 6 months and 12 months follow-up, patients should be monitored by annual cytology or every 2–3 years co-testing. ¹¹⁷ In the case of a positive HPV test and/or abnormal cytology, colposcopic assessment of the vagina is recommended. Colposcopy should be done by an experienced colposcopist. Abnormal colposcopic findings require biopsy.

VaIN may recur after several years, and therefore long-term follow-up is recommended. Because lower genital tract intraepithelial

neoplasia is often multi-zonal, vulvoscopy and anoscopy in the presence of high-grade vulvar lesions should be considered during follow-up of patients treated for VaIN 2/3. 118

Prevention

Prevention of VaIN follows the principles for prevention of squamous intraepithelial neoplasia at other anogenital sites and presumes avoiding risk factors such as smoking, long-term oral contraception, multiple sexual partners, and unsafe sex. Persistent HPV infection, particularly by HPV 16, has been associated with the long-term development of HSIL (VaIN 2/3) and carcinoma of the vagina. ¹¹⁹ Cigarette smoking cessation should be encouraged since, in combination with hr-HPV, it increases the risk of the development of vaginal HSIL when compared with non-smokers. ²⁴

Individuals with impaired immunity, including those with HIV infection, history of transplantation, and receiving immunosuppressive therapy, ^{120–123} as well as patients previously treated for cervical HSIL, are under increased risk for vaginal precancer and cancer and should be under regular surveillance.

Education about regular gynecological examinations, particularly for high risk individuals, can help timely detection and treatment of vaginal precancer. However, prevention by education about avoiding risk factors and adopting a healthy lifestyle cannot be completely effective in eradicating the disease. The implementation of vaccination against HPV infection is expected to contribute to the prevention of VaIN, and thus, cancer of the vagina.

In clinical trials HPV vaccines were highly effective at preventing VaIN caused by vaccine genotypes. ^{124,125} A recent cohort study from Denmark noted lower rates of vaginal HSIL among vaccinated compared with unvaccinated 17- to 26-year-old females (adjusted HR 0.3, 95% CI 0.13 to 0.68); the cumulative incidence of disease was low (as expected given the age of the cohort). ¹²⁶

The major risk factor for developing vaginal HSIL and invasive vaginal cancer is a history of HSIL of the cervix, especially when HPV 16 was the causal type. 127 This risk persists after treatment. By now, there is no strong evidence that the risk for recurrent VaIN may be reduced by adjuvant HPV vaccination. HPV vaccination has been shown to reduce the risk for recurrence after treatment of cervical and anal intraepithelial neoplasia. 128 While data for the protection of recurrent cervical HSIL are robust, numbers for vaginal disease are too small to draw final conclusions.

Immunocompromised Patients

Immunocompromised patients encompass HIV-infected individuals, patients treated with immunosuppressive drugs, and those suffering from autoimmune diseases. These patients are at increased risk for acquisition and persistence of HPV infection, ¹²⁹ development of anogenital intraepithelial neoplasia, and progression to invasive HPV-related cancers. ^{54,130–135} Given the low incidence of VaIN, the low prevalence of immunocompromised population, and the scientific interest for HPV persistence in the HIV-positive population, the only available evidence is about VaIN in HIV-infected patients.

HIV-positive patients show an incidence of VaIN of 0.2 per 100 person-years versus 0.01 per 100 person-years in HIV-negative individuals. ⁵⁴ In individuals living with HIV, VaIN presents at a median age of 39 years (vs 57 in HIV-negative), and is more frequently multifocal and multicentric. ¹³⁶ The strong HPV field effect in the whole lower genital tract is confirmed. ^{25,129,137}

Rates of recurrence and progression of VaIN in HIV-positive and HIV-negative individuals are reported to be 44.8% and 3.4%, respectively, over a median of 68 months follow-up. No risk factors were identified for recurrence or progression, despite a trend in those who were HIV-positive. ¹³⁶

Long-term follow-up of 335 post-hysterectomy patients (both for benign and malignant indications) found a 5-year clearance of abnormal cytology of 116/100 person-years in HIV-negative individuals and 34/100 person-years in HIV-positive patients, ⁵⁴ related to the severity of immunosuppression (CD4+ cells count ¹³⁸). However, most abnormal cytology reports reflect low grade disease or HPV transient infection, with 6.4% risk of ever having an HSIL or worse cytology over 12 years of observation. ⁵⁴ These data were confirmed in HIV-positive patients who underwent hysterectomy for benign conditions: among these patients, colposcopic-guided biopsy for abnormal cytology found VaIN in 29% cases, ¹³⁹ whereas in immunocompetent patients who underwent hysterectomy for benign conditions VaIN was found in only 0.1%. ^{140,141}

Annual vault cytology is recommended, by the Guidelines for the Prevention and Treatment of Opportunistic Infections in Adults and Adolescents with HIV, only for HIV-positive patients with a history of cervical HSIL, adenocarcinoma *in situ*, or invasive cancer. ¹⁴² For individuals older than 65 years, it is recommended to continue screening because of the higher risk of HPV-related diseases. ¹⁴² However, HIV-infected patients who underwent hysterectomy, even without a history of cervical lesion, should not be considered a low-risk population, and thus prolonged surveillance is mandatory to achieve early diagnosis of VaIN and proper treatment.

Low-grade SIL of the vagina (VaIN 1) should be observed. Treatment is considered for bulky warty disease depending on symptoms. For high-grade SIL of the vagina (VaIN 2/3) treatment should be tailored according to location, extension, and focality of the disease. ^{142,143}

There is no evidence concerning the best treatment of VaIN in immunocompromised patients. Topical treatments such as imiquimod or 5-FU are acceptable and have proved to be effective in an immunocompetent population, ^{97,144} particularly in treating multicentric HPV-related diseases without aggressive and mutilating surgery. Cold-knife partial vaginectomy or CO₂ laser skinning vaginectomy must be reserved for recurrent cases refractory to conservative management, as they are associated with important morbidities. Highly active antiretroviral therapy could have a positive impact also on the incidence and prognosis of VaIN, as already demonstrated for cervical, vulvar, and anal SIL, ^{134,135,145,146} but further studies are needed to assess its impact.

Education and Information

Patients with VaIN need clear and up-to-date information on the range of treatment options, including its risks and benefits, as well as the need for follow-up and risk of recurrence. Such information should improve decision-making and encourage attendance for surveillance post-treatment. However, no published trials or studies on this topic were identified in the performed literature search.

The internet is widely used as a source of health information which can help in increasing the awareness of current evidence and help decision-making. Online patient forums are an accessible source of help and mutual support. They allow patients to share their lived experience with others anywhere in the world. These forums allow an anonymous and non-judgemental environment which is important with vaginal disease, which is uncommon and a possible source of embarrassment.

Adherence to follow-up is particularly important for vaginal disease as VaIN has no signs or symptoms to alert the patient, and self-examination of the vagina is not possible.

Quality of Life and Psychological Sequelae of Vaginal Intraepithelial Neoplasia and its Treatment

While VaIN is symptomless and often only recognized in investigation or follow-up of cervical disease, the effects of treatment can have an impact on quality of life and result in psychological and psychosexual issues ranging from concerns around

HPV infection and the risk of developing cancer to the after-effects of treatment.

Clinical surveillance on patients undergoing treatment for CIN and follow-up showed that while physicians consider risk as a reason for prevention, patients think of risk as 'being sick'. 147 Similarly, after treatment of VaIN, patients are faced with the potential risk of recurrence and the need for regular surveillance. They must deal with great uncertainty and perceive the process of ongoing gynecological review as an illness, which can affect their personal well-being and social relations.

Excisional treatments are associated with higher risks of sexual dysfunction, persistent pain, and scarring. Side effects of topical therapies include local burning and soreness which may interfere with usual activities. Radiotherapy, although uncommonly used for treating VaIN, may result in vaginal narrowing and atrophy. Studies of post-menopausal individuals clearly show that

CONSENSUS STATEMENTS

- The management of VaIN varies according to the grade of the lesion: VaIN 1 (low grade vaginal SIL) can be subjected to follow-up, while VaIN 2/3 (highgrade vaginal SIL) should be treated. (Agreement 90%)
- Treatment needs individualization according to the patient's characteristics, disease extension, and previous therapeutic procedures.
 (Agreement 100%)
- Surgical excision is the mainstay of treatment and should be performed if invasion cannot be excluded. Total vaginectomy is used only in highly selected cases of extensive and persistent disease. (Agreement 100%)
- CO₂ laser may be used as both an ablation method and excisional one. Reported cure rates after laser excision and laser ablation are similar. (Agreement 90%)
- Topical agents are useful for persistent, multifocal lesions or for patients who cannot undergo surgical treatment. (Agreement 95%)
- Imiquimod was associated with the lowest recurrence rate, highest HPV clearance, and can be considered the best topical medicament approach. (Agreement 100%)
- Trichloroacetic acid and 5-fluorouracil are historical options and should be discouraged (Agreement 100%)
- For VaIN after hysterectomy for CIN 3, laser vaporization and topical agents are not the best options, since they cannot reach epithelium buried in the vaginal scar. In these cases surgical options are preferable. (Agreement 100%)
- Brachytherapy has a high overall success rate, but due to late side effects should be reserved for poor surgical candidates, those who have multifocal disease, and those who have failed prior treatments. (Agreement 100%)

- 10. VaIN tends to recur and ensuring patient adherence to close follow-up visits is of utmost importance. The first evaluation should be performed at 6 months with cytology and HPV test during 2 years and annually thereafter. (Agreement 100%)
- The implementation of vaccination against HPV infection is expected to contribute to the prevention of VaIN, and thus cancer of the vagina.
 (Agreement 100%)
- The effects of treatment can have an impact on quality of life and result in psychological and psychosexual issues which should be addressed. (Agreement 100%)
- 13. Patients with VaIN need clear and up-to-date information on a range of treatment options including risks and benefits, as well as the need for follow-up and the risk of recurrence. (Agreement 100%)

vaginal atrophy and dyspareunia are associated with a significantly higher incidence of depression, major depressive disorder, and anxiety. ¹⁴⁸ This observation may be well applied to patients after treatment of vaginal SIL.

Issues which have an impact on quality of life, including sexual function, need to be discussed with the patients when agreeing on treatment. ¹⁴ Information and support from a specialist nurse should also involve the patient's partner.

REFERENCES

- Preti M, Joura E, Vieira-Baptista P, et al. The European Society of Gynaecological Oncology (ESGO), the International Society for the Study of Vulvovaginal Disease (ISSVD), the European College for the Study of Vulval Disease (ECSVD) and the European Federation for Colposcopy (EFC) consensus statements on pre-invasive vulvar lesions. Int J Gynecol Cancer 2022;32:830–785.
- Darragh TM, Colgan TJ, Cox JT, et al. The lower anogenital squamous terminology standardization project for HPV-associated lesions: background and consensus recommendations from the College of American Pathologists and the American Society for Colposcopy and Cervical Pathology. J Low Genit Tract Dis 2012;16:205–163.
- Chiu T-L, Jones RW, et al. Multifocal multicentric squamous cell carcinomas arising in vulvovaginal lichen planus. *J Low Genit Tract Dis* 2011;15:246–239.
- Regauer S, Reich O, Kashofer K, et al. HPV-negative squamous cell carcinomas of the cervix with special focus on intraepithelial precursor lesions. Am J Surg Pathol 2022;46:147

 –89.
- WHO Classification of Tumors Editorial Board. Female genital tumors, WHO classification of tumors, 5th edition, volume 4; 2020.
- Bornstein J, Bentley J, Bösze P, et al. 2011 colposcopic terminology of the International Federation for Cervical Pathology and Colposcopy. Obstet Gynecol 2012;120:166–94.
- Sopracordevole F, Barbero M, Clemente N, et al. Colposcopic patterns of vaginal intraepithelial neoplasia: a study from the Italian Society of Colposcopy and Cervico-Vaginal Pathology. Eur J Cancer Prev 2018;27: 152–145.
- Zhou Q, Zhang F, Sui L, et al. Application of 2011 International Federation for Cervical Pathology and Colposcopy terminology on the detection of vaginal intraepithelial neoplasia. *Cancer Manag Res* 2020;12:5987–5892.

- Stuebs FA, Koch MC, Mehlhorn G, et al. Accuracy of colposcopic findings in detecting vaginal intraepithelial neoplasia: a retrospective study. Arch Gynecol Obstet 2020;301:769–692.
- Reich O, Pickel H, et al. 100 years of iodine testing of the cervix: a critical review and implications for the future. Eur J Obstet Gynecol Reprod Biol 2021;261:34-6.
- Piccoli R, Mandato VD, Lavitola G, et al. Atypical squamous cells and low squamous intraepithelial lesions in postmenopausal women: implications for management. *Eur J Obstet Gynecol Reprod Biol* 2008; 140:269–195.
- Boonlikit S, Noinual N, et al. Vaginal intraepithelial neoplasia: a retrospective analysis of clinical features and colpohistology. J Obstet Gynaecol Res 2010;36:94–6.
- Indraccolo U, Baldoni A, et al. A simplified classification for describing colposcopic vaginal patterns. J Low Genit Tract Dis 2012;16:75–66.
- Gurumurthy M, Cruickshank ME, et al. Management of vaginal intraepithelial neoplasia. J Low Genit Tract Dis 2012;16:306–294.
- Cardosi RJ, Bomalaski JJ, Hoffman MS, et al. Diagnosis and management of vulvar and vaginal intraepithelial neoplasia. Obstet Gynecol Clin North Am 2001;28:685–17.
- Frega A, Sopracordevole F, Assorgi C, et al. Vaginal intraepithelial neoplasia: a therapeutical dilemma. Anticancer Res 2013;33:29–9.
- Sopracordevole F, Barbero M, Clemente N, et al. High-grade vaginal intraepithelial neoplasia and risk of progression to vaginal cancer: a multicentre study of the Italian Society of Colposcopy and Cervico-Vaginal Pathology (SICPCV). Eur Rev Med Pharmacol Sci 2016;20:818–794.
- Sillman FH, Fruchter RG, Chen YS, et al. Vaginal intraepithelial neoplasia: risk factors for persistence, recurrence, and invasion and its management. Am J Obstet Gynecol 1997;176(1 Pt 1):93–84.
- González Bosquet E, Torres A, Busquets M, et al. Prognostic factors for the development of vaginal intraepithelial neoplasia. Eur J Gynaecol Oncol 2008;29:43–38.
- Kurdgelashvili G, Dores GM, Srour SA, et al. Incidence of potentially human papillomavirus-related neoplasms in the United States, 1978 to 2007. Cancer 2013;119:2291–2282.
- Levi F, Randimbison L, La Vecchia C, et al. Descriptive epidemiology of vulvar and vaginal cancers in Vaud, Sswitzerland, 1974-1994. Ann Oncol 1998;9:1229–1197.
- Bertoli HK, Baandrup L, Aalborg GL, et al. Time trends in the incidence and survival of vaginal squamous cell carcinoma and high-grade vaginal intraepithelial neoplasia in Denmark - a nationwide population-based study. Gynecol Oncol 2020;158:734–725.
- Bertoli HK, Rasmussen CL, Sand FL, et al. Human papillomavirus and p16 in squamous cell carcinoma and intraepithelial neoplasia of the vagina. *Int J Cancer* 2019;145:78–8.
- Sherman JF, Mount SL, Evans MF, et al. Smoking increases the risk of high-grade vaginal intraepithelial neoplasia in women with oncogenic human papillomavirus. *Gynecol Oncol* 2008;110:396–5.
- Jamieson DJ, Paramsothy P, Cu-Uvin S, et al. Vulvar, vaginal, and perianal intraepithelial neoplasia in women with or at risk for human immunodeficiency virus. Obstet Gynecol 2006;107:1023–1015.
- Schockaert S, Poppe W, Arbyn M, et al. Incidence of vaginal intraepithelial neoplasia after hysterectomy for cervical intraepithelial neoplasia: a retrospective study. Am J Obstet Gynecol 2008;199:113.
- Dodge JA, Eltabbakh GH, Mount SL, et al. Clinical features and risk of recurrence among patients with vaginal intraepithelial neoplasia. *Gynecol Oncol* 2001;83:363–354.
- Gunderson CC, Nugent EK, Elfrink SH, et al. A contemporary analysis
 of epidemiology and management of vaginal intraepithelial neoplasia.
 Am J Obstet Gynecol 2013;208:410.
- Ratnavelu N, Patel A, Fisher AD, et al. High-grade vaginal intraepithelial neoplasia: can we be selective about who we treat? *BJOG* 2013;120: 887–794.

- Liao JB, Jean S, Wilkinson-Ryan I, et al. Vaginal intraepithelial neoplasia (VaIN) after radiation therapy for gynecologic malignancies: a clinically recalcitrant entity. Gynecol Oncol 2011;120:108–96.
- Pang L, Li L, Zhu L, et al. Malignant transformation of vaginal adenosis to clear cell carcinoma without prenatal diethylstilbestrol exposure: a case report and literature review. BMC Cancer 2019; 19:798.
- Adebamowo SN, Adeyemo AA, Rotimi CN, et al. Genome-wide association study of prevalent and persistent cervical high-risk human papillomavirus (HPV) infection. BMC Med Genet 2020;21:231.
- Brown MA, Leo PJ, et al. Genetic susceptibility to cervical neoplasia. *Papillomavirus Res* 2019;7:132–128.
- Bowden SJ, Bodinier B, Kalliala I, et al. Genetic variation in cervical preinvasive and invasive disease: a genome-wide association study. *Lancet Oncol* 2021;22:548–491.
- Espinoza H, Ha KT, Pham TT, et al. Genetic predisposition to persistent human papillomavirus-infection and virus-induced cancers. *Microorganisms* 2021;9:2092.
- von Knebel Doeberitz M, Prigge E-S, et al. Role of DNA methylation in HPV associated lesions. *Papillomavirus Res* 2019;7:180–177.
- Del Pino M, Sierra A, Marimon L, et al. CADM1, MAL, and mir124 promoter methylation as biomarkers of transforming cervical intrapithelial lesions. *Int J Mol Sci* 2019;20:2262.
- Phillips S, Cassells K, Garland SM, et al. Gene methylation of CADM1 and MAL identified as a biomarker of high grade anal intraepithelial neoplasia. Sci Rep 2022;12:3565.
- Brusselaers N, Shrestha S, van de Wijgert J, et al. Vaginal dysbiosis and the risk of human papillomavirus and cervical cancer: systematic review and meta-analysis. Am J Obstet Gynecol 2019;221:9–9.
- Mitra A, MacIntyre DA, Lee YS, et al. Cervical intraepithelial neoplasia disease progression is associated with increased vaginal microbiome diversity. Sci Rep 2015;5:16865.
- Gillet E, Meys JFA, Verstraelen H, et al. Association between bacterial vaginosis and cervical intraepithelial neoplasia: systematic review and meta-analysis. PLoS One 2012;7:e45201.
- Plisko O, Zodzika J, Jermakova I, et al. Aerobic vaginitis underestimated risk factor for cervical intraepithelial neoplasia. *Diagnostics (Basel)* 2021; 11:97.
- Kyrgiou M, Moscicki A-B, et al. Vaginal microbiome and cervical cancer. Semin Cancer Biol 2022;86:189–91.
- Ravel J, Gajer P, Abdo Z, et al. Vaginal microbiome of reproductive-age women. Proc Natl Acad Sci U S A 2011;108 Suppl 1:4680–4673.
- Norenhag J, Du J, Olovsson M, et al. The vaginal microbiota, human papillomavirus and cervical dysplasia: a systematic review and network meta-analysis. BJOG 2020;127:171–91.
- Zhou F-Y, Zhou Q, Zhu Z-Y, et al. Types and viral load of human papillomavirus, and vaginal microbiota in vaginal intraepithelial neoplasia: a cross-sectional study. *Ann Transl Med* 2020;8:1408.
- Mitra A, MacIntyre DA, Paraskevaidi M, et al. The vaginal microbiota and innate immunity after local excisional treatment for cervical intraepithelial neoplasia. Genome Med 2021;13:176.
- 48. Mitra A, MacIntyre DA, Marchesi JR, et al. The vaginal microbiota, human papillomavirus infection and cervical intraepithelial neoplasia: what do we know and where are we going next? *Microbiome* 2016;4:58.
- Mitrović-Jovanović A, Stanimirović B, Nikolić B, et al. Cervical, vaginal and vulvar intraepithelial neoplasms. *Vojnosanit Pregl* 2011;68: 1051–1045.
- Adams TS, Cuello MA, et al. Cancer of the vagina. Int J Gynaecol Obstet 2018;143 Suppl 2:14–7.
- Li H, Guo Y, Zhang J, et al. Risk factors for the development of vaginal intraepithelial neoplasia. *Chin Med J (Engl)* 2012;125:1219–1196.

- Preti M, Rosso S, Micheletti L, et al. Risk of HPV-related extra-cervical cancers in women treated for cervical intraepithelial neoplasia. BMC Cancer 2020;20:972.
- Cao D, Wu D, Xu Y, et al. Vaginal intraepithelial neoplasia in patients after total hysterectomy. Curr Probl Cancer 2021;45:100687.
- Massad LS, Xie X, Greenblatt RM, et al. Effect of human immunodeficiency virus infection on the prevalence and incidence of vaginal intraepithelial neoplasia. Obstet Gynecol 2012;119:582–573.
- Bornstein J, Adam E, Adler-Storthz K, et al. Development of cervical and vaginal squamous cell neoplasia as a late consequence of in utero exposure to diethylstilbestrol. *Obstet Gynecol Surv* 1988; 43:15–6.
- Cong Q, Song Y, Wang Q, et al. A retrospective study of cytology, highrisk HPV, and colposcopy results of vaginal intraepithelial neoplasia patients. *Biomed Res Int* 2018;2018:5894801.
- Zhang L, Wang Q, Zhang H, et al. Screening history in vaginal precancer and cancer: a retrospective study of 2131 cases in China. *Cancer Manag Res* 2021;13:8855–8792.
- Reich O, et al. Colposcopy of the vagina. In: Burghardt's Primary Care Colposcopy: Textbook and Atlas. Stuttgart: Thieme; 2017.
- Kim MK, Lee IH, Lee KH, et al. Clinical outcomes and risk of recurrence among patients with vaginal intraepithelial neoplasia: a comprehensive analysis of 576 cases. J Gynecol Oncol 2018;29:e6.
- Zeligs KP, Byrd K, Tarney CM, et al. A clinicopathologic study of vaginal intraepithelial neoplasia. Obstet Gynecol 2013;122:1223–1193.
- Aho M, Vesterinen E, Meyer B, et al. Natural history of vaginal intraepithelial neoplasia. *Cancer* 1991;68:195–188.
- Rome RM, England PG, et al. Management of vaginal intraepithelial neoplasia: a series of 132 cases with long-term follow-up. *Int J Gynecol Cancer* 2000;10:382–292.
- Ao M, Zheng D, Wang J, et al. Risk factors analysis of persistence, progression and recurrence in vaginal intraepithelial neoplasia. *Gynecol Oncol* 2021;162:584–575.
- Field A, Bhagat N, Clark S, et al. Vaginal intraepithelial neoplasia: a retrospective study of treatment and outcomes among a cohort of UK women. J Low Genit Tract Dis 2020;24:43

 –36.
- Hodeib M, Cohen JG, Mehta S, et al. Recurrence and risk of progression to lower genital tract malignancy in women with high grade vain. *Gynecol Oncol* 2016:141:507

 –497.
- Cheng D, Ng TY, Ngan HY, et al. Wide local excision (WLE) for vaginal intraepithelial neoplasia (VaIN). Acta Obstet Gynecol Scand 1999;78:
- Chai YK, Cheung SYC, Chan KKL, et al. Outcome of vaginal stripping for vaginal intraepithelial neoplasia: a 20-year observational study. *J Obstet Gynaecol Res* 2020;46:2511–2504.
- Sopracordevole F, Clemente N, Barbero M, et al. Colposcopic patterns of vaginal intraepithelial neoplasia: a focus on low-grade lesions. *Eur Rev Med Pharmacol Sci* 2017;21:2823–2815.
- Atay V, Muhcu M, Caliskan A, et al. Treatment of vaginal intraepithelial neoplasia. Cancer Ther 2007; 5:19–9.
- Indermaur MD, Martino MA, Fiorica JV, et al. Upper vaginectomy for the treatment of vaginal intraepithelial neoplasia. Am J Obstet Gynecol 2005; 193:577–497;
- Luyten A, Hastor H, Vasileva T, et al. Laser-skinning colpectomy for extended vaginal intraepithelial neoplasia and microinvasive cancer. Gynecol Oncol 2014;135:217–195.
- Bhati P, Samynathan K, Sebastian A, et al. Proximal partial vaginectomy for vaginal intraepithelial neoplasia. J Obstet Gynaecol India 2019;69: 160–156.
- Youn JH, Lee MA, Ju W, et al. Total vaginectomy for refractory vaginal intraepithelial neoplasia III of the vaginal vault. Obstet Gynecol Sci 2016; 59:71–67.

- Matsuo K, Chi DS, Walker LD, et al. Ultrasonic surgical aspiration for vaginal intraepithelial neoplasia. *Int J Gynecol Obstet* 2009; 105:71–68.
- Robinson JB, Sun CC, Bodurka-Bevers D, et al. Cavitational ultrasonic surgical aspiration for the treatment of vaginal intraepithelial neoplasia. *Gynecol Oncol* 2000;78:235–194.
- Powell JL, Asbery DS, et al. Treatment of vaginal dysplasia: just a simple loop electrosurgical excision procedure? Am J Obstet Gynecol 2000;182: 731–729.
- Massad LS, et al. Outcomes after diagnosis of vaginal intraepithelial neoplasia. J Low Genit Tract Dis 2008;12:16–7.
- Terzakis E, Androutsopoulos G, Zygouris D, et al. Loop electrosurgical excision procedure in Greek patients with vaginal intraepithelial neoplasia and history of cervical cancer. Eur J Gynaecol Oncol 2011;32:530–527.
- Sopracordevole F, Clemente N, Di Giuseppe J, et al. Clinical characteristics and long-term follow-up of patients treated for high-grade vaginal intraepithelial neoplasia: results from a 20-year survey in Italy. J Low Genit Tract Dis 2020;24:381–375.
- Cui C, Xiao Y, Lin E, et al. Precise measurement of the thickness of vaginal intraepithelial neoplasia. J Low Genit Tract Dis 2022;26:245–236.
- Jentschke M, Hoffmeister V, Soergel P, et al. Clinical presentation, treatment and outcome of vaginal intraepithelial neoplasia. *Arch Gynecol Obstet* 2016;293:415

 –406.
- Wang Y, Kong W-M, Wu Y-M, et al. Therapeutic effect of laser vaporization for vaginal intraepithelial neoplasia following hysterectomy due to premalignant and malignant lesions. *J Obstet Gynaecol Res* 2014; 40:1740–1733.
- Perrotta M, Marchitelli CE, Velazco AF, et al. Use of CO2 laser vaporization for the treatment of high-grade vaginal intraepithelial neoplasia. J Low Genit Tract Dis 2013;17:23–16.
- Wee WW, Chia YN, Yam PKL, et al. Diagnosis and treatment of vaginal intraepithelial neoplasia. *Int J Gynaecol Obstet* 2012;117:15–8.
- Yalcin OT, Rutherford TJ, Chambers SK, et al. Vaginal intraepithelial neoplasia: treatment by carbon dioxide laser and risk factors for failure. Eur J Obstet Gynecol Reprod Biol 2003;106:64–56.
- Zhang T, Hu R, Tang Y, et al. The effect of local photodynamic therapy with 5-aminolevulinic acid in the treatment of vaginal intraepithelial lesions with high-risk HPV infection. *Photodiagnosis Photodyn Ther* 2022;37:102728.
- Fehr MK, Hornung R, Degen A, et al. Photodynamic therapy of vulvar and vaginal condyloma and intraepithelial neoplasia using topically applied 5-aminolevulinic acid. *Lasers Surg Med* 2002;30:273–264.
- 88. Su Y, Zhang Y, Tong Y, et al. Effect and rational application of topical photodynamic therapy (PDT) with 5-aminolevulinic acid (5-ALA) for treatment of cervical intraepithelial neoplasia with vaginal intraepithelial neoplasia. *Photodiagnosis Photodyn Ther* 2022;37:102634.
- Hu Z, Zheng H, Zeng K, et al. Patterns of multiple human papillomavirus clearance during 5-aminolevulinic acid-based photodynamic therapy in patients with genital warts. *Photodiagnosis Photodyn Ther* 2021;35: 102454.
- Chen L, Hu D, Xu S, et al. Clinical features, treatment and outcomes of vaginal intraepithelial neoplasia in a Chinese tertiary centre. *Ir J Med Sci* 2016;185:111–107.
- Beavis A, Najjar O, Murdock T, et al. Treatment of vulvar and vaginal dysplasia: plasma energy ablation versus carbon dioxide laser ablation. *Int* J Gynecol Cancer 2021;31:1410–1405.
- Diakomanolis E, Rodolakis A, Boulgaris Z, et al. Treatment of vaginal intraepithelial neoplasia with laser ablation and upper vaginectomy. *Gynecol Obstet Invest* 2002;54:17–3.
- Chen F-P, et al. Efficacy of imiquimod 5% cream for persistent human papillomavirus in genital intraepithelial neoplasm. *Taiwan J Obstet Gynecol* 2013;52:475–467.

- Lin C-T, Qiu J-T, Wang C-J, et al. Topical imiquimod treatment for human papillomavirus infection in patients with and without cervical/vaginal intraepithelial neoplasia. *Taiwan J Obstet Gynecol* 2012;51:533–525.
- Buck HW, Guth KJ, et al. Treatment of vaginal intraepithelial neoplasia (primarily low grade) with imiquimod 5 % cream. J Low Genit Tract Dis 2003;7:290–287.
- Tainio K, Jakobsson M, Louvanto K, et al. Randomised trial on treatment of vaginal intraepithelial neoplasia - imiquimod, laser vaporisation and expectant management. *Int J Cancer* 2016;139:2353–2345.
- Inayama Y, Yamanishi Y, Nakatani E, et al. Imiquimod for vaginal intraepithelial neoplasia 2-3: a systematic review and meta-analysis. *Gynecol Oncol* 2021:160:140–133.
- Fiascone S, Vitonis AF, Feldman S, et al. Topical 5-fluorouracil for women with high-grade vaginal intraepithelial neoplasia. Obstet Gynecol 2017;130:1237–1194.
- Gonzalez-Sanchez JL, Flores-Murrieta G, Deolarte-Melgarejo JM, et al. Effectiveness of 5-fluorouracil in the treatment of vaginal intraepithelial neoplasia in a Mexican population. *J Low Genit Tract Dis* 1998;2: 221–217.
- Murta EFC, Neves Junior MA, Sempionato LRF, et al. Vaginal intraepithelial neoplasia: clinical-therapeutic analysis of 33 cases. *Arch Gynecol Obstet* 2005;272:261–257.
- Taner ZM, Taskiran C, Onan AM, et al. Therapeutic value of trichloroacetic acid in the treatment of isolated genital warts on the external female genitalia. *J Reprod Med* 2007;52:521–516.
- Rhodes HE, Chenevert L, Munsell M, et al. Vaginal intraepithelial neoplasia (VaIN 2/3): comparing clinical outcomes of treatment with intravaginal estrogen. J Low Genit Tract Dis 2014;18:115–94.
- 103. Mock U, Kucera H, Fellner C, et al. High-dose-rate (HDR) brachytherapy with or without external beam radiotherapy in the treatment of primary vaginal carcinoma: long-term results and side effects. *Int J Radiat Oncol Biol Phys* 2003;56:950–943.
- Blanchard P, Monnier L, Dumas I, et al. Low-dose-rate definitive brachytherapy for high-grade vaginal intraepithelial neoplasia. *Oncologist* 2011;16:182–174.
- Zolciak-Siwinska A, Gruszczynska E, Jonska-Gmyrek J, et al. Brachytherapy for vaginal intraepithelial neoplasia. Eur J Obstet Gynecol Reprod Biol 2015;194:73–66.
- Song JH, Lee JH, Lee JH, et al. High-dose-rate brachytherapy for the treatment of vaginal intraepithelial neoplasia. *Cancer Res Treat* 2014;46: 74–6.
- Graham K, Wright K, Cadwallader B, et al. 20-year retrospective review of medium dose rate intracavitary brachytherapy in VAIN3. *Gynecol Oncol* 2007:106:105–94.
- Sasagasako N, Kosaka K, Sagae Y, et al. Recurrent vaginal intraepithelial neoplasia successfully treated with topical imiquimod: a case report. *Mol Clin Oncol* 2020;13:19.
- 109. Yao H, Zhang H, Pu X, et al. Photodynamic therapy combined with carbon dioxide laser for low-grade vaginal intraepithelial neoplasia: a retrospective analysis. *Photodiagnosis Photodyn Ther* 2020;30:101731.
- 110. Bogani G, Ditto A, Martinelli F, et al. LASER treatment for women with high-grade vaginal intraepithelial neoplasia: a propensity-matched analysis on the efficacy of ablative versus excisional procedures. *Lasers* Surg Med 2018;50:933–924.
- von Gruenigen VE, Gibbons HE, Gibbins K, et al. Surgical treatments for vulvar and vaginal dysplasia: a randomized controlled trial. *Obstet Gynecol* 2007;109:942–935.
- García-Iglesias Á, et al. CO2 laser treatment for vaginal intraepithelial neoplasia, assessment of recurrence. J Gynecol Res Obstet 2016;2:017–3.
- 113. Yu D, Qu P, Liu M, et al. Clinical presentation, treatment, and outcomes associated with vaginal intraepithelial neoplasia: a retrospective study of 118 patients. J Obstet Gynaecol Res 2021;47:1624–1594.

- 114. Cho HW, Hong JH, Lee JK, et al. Detection of high-risk human papillomavirus infection and treatment of high-grade vaginal intraepithelial neoplasia: a single-institution study. *Int J Gynaecol Obstet* 2021:154:227–195.
- Coutinho L, Sousa R, Branco EC, et al. Neoplasia intraepitelial vaginal de alto grau – revisão de 23 casos. Acta Obstet Ginecol Port 2014;8:240–236.
- De Vuyst H, Clifford GM, Nascimento MC, et al. Prevalence and type distribution of human papillomavirus in carcinoma and intraepithelial neoplasia of the vulva, vagina and anus: a meta-analysis. *Int J Cancer* 2009;124:1626–1590.
- 117. Khan MJ, Massad LS, Kinney W, et al. A common clinical dilemma: management of abnormal vaginal cytology and human papillomavirus test results. *Gynecol Oncol* 2016;141:364–294.
- Kesić V, Vieira-Baptista P, Stockdale CK, et al. Early diagnostics of vulvar intraepithelial neoplasia. Cancers (Basel) 2022;14:1822.
- Lamos C, Mihaljevic C, Aulmann S, et al. Detection of human papillomavirus infection in patients with vaginal intraepithelial neoplasia. *PLoS One* 2016;11:e0167386.
- World Health Organization. New WHO recommendations on screening and treatment to prevent cervical cancer among women living with HIV: policy brief; 2022.
- Thimm MA, Rositch AF, VandenBussche C, et al. Lower genital tract dysplasia in female solid organ transplant recipients. *Obstet Gynecol* 2019:134:385–291.
- Kim SC, Glynn RJ, Giovannucci E, et al. Risk of high-grade cervical dysplasia and cervical cancer in women with systemic inflammatory diseases: a population-based cohort study. *Ann Rheum Dis* 2015;74: 1360–1353.
- 123. Foster E, Malloy MJ, Jokubaitis VG, et al. Increased risk of cervical dysplasia in females with autoimmune conditions - results from an Australia database linkage study. PLoS One 2020;15:e0234813.
- 124. Dillner J, Kjaer SK, Wheeler CM, et al. Four year efficacy of prophylactic human papillomavirus quadrivalent vaccine against low grade cervical, vulvar, and vaginal intraepithelial neoplasia and anogenital warts: randomised controlled trial. *BMJ* 2010;341:c3493.
- 125. Joura EA, Leodolter S, Hernandez-Avila M, et al. Efficacy of a quadrivalent prophylactic human papillomavirus (types 6, 11, 16, and 18) L1 virus-like-particle vaccine against high-grade vulval and vaginal lesions: a combined analysis of three randomised clinical trials. *Lancet* 2007;369:1693–991.
- Dehlendorff C, Baandrup L, Kjaer SK, et al. Real-world effectiveness of human papillomavirus vaccination against vulvovaginal high-grade precancerous lesions and cancers. J Natl Cancer Inst 2021;113:869–795.
- 127. Ebisch RMF, Rutten DWE, IntHout J, et al. Long-lasting increased risk of human papillomavirus-related carcinomas and premalignancies after cervical intraepithelial neoplasia grade 3: a population-based cohort study. J Clin Oncol 2017;35:2542–2492.
- 128. Di Donato V, Caruso G, Bogani G, et al. HPV vaccination after primary treatment of HPV-related disease across different organ sites: a multidisciplinary comprehensive review and meta-analysis. *Vaccines* (Basel) 2022:10:239.
- Dreyer G, et al. Clinical implications of the interaction between HPV and HIV infections. Best Pract Res Clin Obstet Gynaecol 2018;47:95

 –11.
- Vangipuram R, Tyring SK, et al. AIDS-associated malignancies. Cancer Treat Res 2019;177:1–20.
- Rubinstein PG, Aboulafia DM, Zloza A, et al. Malignancies in HIV/AIDS: from epidemiology to therapeutic challenges. AIDS 2014;28:453–388.
- Carbone A, Vaccher E, Gloghini A, et al. Diagnosis and management of lymphomas and other cancers in HIV-infected patients. *Nat Rev Clin Oncol* 2014;11:223–185.
- Conley LJ, Ellerbrock TV, Bush TJ, et al. HIV-1 infection and risk of vulvovaginal and perianal condylomata acuminata and intraepithelial neoplasia: a prospective cohort study. *Lancet* 2002;359:108–95.

- 134. Grulich AE, van Leeuwen MT, Falster MO, et al. Incidence of cancers in people with HIV/AIDS compared with immunosuppressed transplant recipients: a meta-analysis. *Lancet* 2007;370:59–8.
- Denny L, Boa R, Williamson A-L, et al. Human papillomavirus infection and cervical disease in human immunodeficiency virus-1-infected women. *Obstet Gynecol* 2008;111:1380–1373.
- Bradbury M, Xercavins N, García-Jiménez Á, et al. Vaginal intraepithelial neoplasia: clinical presentation, management, and outcomes in relation to HIV infection status. J Low Genit Tract Dis 2019;23:7–5.
- Toby M, Conway K, Sethi G, et al. Usual vulval intraepithelial neoplasia in HIV-positive women - a case series. *Int J STD AIDS* 2016;27: 1253–1247.
- Okoye JO, Erinle C, Ngokere AA, et al. Low CD4 cells and viral co-infection increase the risk of VaIN: use of SCCA1 and ki67 as diagno-prognostic biomarkers. *Pathophysiology* 2018;25:51–45.
- Smeltzer S, Yu X, Schmeler K, et al. Abnormal vaginal pap test results after hysterectomy in human immunodeficiency virus-infected women. *Obstet Gynecol* 2016;128:52–45.
- Pearce KF, Haefner HK, Sarwar SF, et al. Cytopathological findings on vaginal papanicolaou smears after hysterectomy for benign gynecologic disease. N Engl J Med 1996;335:1559–1497.
- Piscitelli JT, Bastian LA, Wilkes A, et al. Cytologic screening after hysterectomy for benign disease. Am J Obstet Gynecol 1995; 173:424–394;
- 142. Guidelines for the prevention and treatment of opportunistic infections in adults and adolescents with HIV; Available: https://clinicalinfo.hiv.gov/en/ guidelines/hiv-clinical-guidelines-adult-and-adolescent-opportunisticinfections/human-0?view=full [Accessed 12 Jan 2023].
- 143. Wielgos A, Pietrzak B, Suchonska B, et al. A six-year gynecological follow-up of immunosuppressed women with a high-risk human papillomavirus infection. Int J Environ Res Public Health 2022;19:3531.
- 144. Tranoulis A, Georgiou D, Laios A, et al. 5-flouorouracil is an attractive medical treatment in women with vaginal intraepithelial neoplasia: a meta-analysis. J Low Genit Tract Dis 2018;22:375–294.
- 145. Massad LS, Silverberg MJ, Springer G, et al. Effect of antiretroviral therapy on the incidence of genital warts and vulvar neoplasia among women with the human immunodeficiency virus. Am J Obstet Gynecol 2004;190:1241–1233.
- 146. Kelly H, Chikandiwa A, Alemany Vilches L, et al. Association of antiretroviral therapy with anal high-risk human papillomavirus, anal intraepithelial neoplasia, and anal cancer in people living with HIV: a systematic review and meta-analysis. *Lancet HIV* 2020;7:e262–184.
- Conway EL, Farmer KC, Lynch WJ, et al. Quality of life valuations of HPV-associated cancer health states by the general population. Sex Transm Infect 2012;88:517

 –496.
- Herson M, Kulkarni J, et al. Hormonal agents for the treatment of depression associated with the menopause. *Drugs Aging* 2022;39: 607–589.
- 149. Koyanagi Y, Kubo C, Nagata S, et al. Detection of pagetoid urothelial intraepithelial neoplasia extending to the vagina by cervical screening cytology: a case report with renewed immunochemical summary. *Diagn Pathol* 2019;14:9.
- Brown HM, Wilkinson EJ, et al. Uroplakin-III to distinguish primary vulvar paget disease from Paget disease secondary to urothelial carcinoma. *Hum Pathol* 2002;33:545–537.
- Konstantinova AM, Kazakov DV, et al. Extramammary Paget disease of the vulva. Semin Diagn Pathol 2021;38:50687.
- Liao X, Liu X, Fan X, et al. Perianal Paget's disease: a clinicopathological and immunohistochemical study of 13 cases. *Diagn Pathol* 2020;15:29.
- 153. Parra-Medina R, Morales SD, et al. Diagnostic utility of epithelial and melanocitic markers with double sequential immunohistochemical staining in differentiating melanoma in situ from invasive melanoma. Ann Diagn Pathol 2017;26:70–66.